FETAL THYMUS - REVIEW



Author: Maria Respondek-Liberska^{1,2}

¹Department of Diagnoses and Prevention Fetal Malformations Medical University of Lodz ²Department of Prenatal Cardiology, Polish Mother's Memorial Hospital Research Institute

PRENAT CARDIO. 2014 MAR;4(1):9-12 DOI 10.12847/03142

Abstract

This is review of the literature regarding fetal thymus development, its role in immune system, research regarding prenatal thymus evaluation in fetal congenital heart defects, abnormal karyotypes, intrauterine growth restriction. The methods of fetal type measurements both in singelton and multiple pregnancies are discussed and presented.

Key words: role of the thymus, thymus measurements

INTRODUCTION

The thymus (latin:. glandula thymus) is a specialized organ of the immune system located in the anterior mediastinum, behind the sternum which is the primary and central lymphatic organ that controls the development of peripheral (secondary) lymphoid

tissues in the prenatal and postnatal period. Within the thymus, T-cells, critical to the adaptive immune system, mature.

Each T cell attacks a foreign substance which it identifies with its T cell receptor. T cells have receptors which are generated by randomly shuffling gene segments. Each T cell attacks a different antigen. T cells that attack the body's own proteins are eliminated in the thymus.

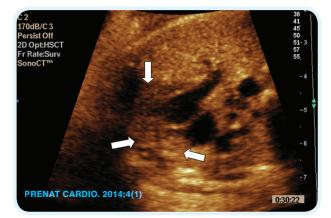

Photo 1. Normal 3 vessels view in fetal mediastinum and thymus

How to Cite this Article: Respondek-Liberska M. Fetal thymus - review Prenat Cardio. 2014 Mar;4(1):9-12 Thymic epithelial cells express major proteins from elsewhere in the body. First, T cells undergo "Positive Selection" whereby the cell comes in contact with the Major histocompatibility complex self-MHC expressed by thymic epithelial cells; those with no interaction are

destroyed. Secondly, the T cell undergoes "Negative Selection" by interacting with thymic dendritic cells whereby T cells with high affinity interaction are eliminated through apoptosis (to avoid autoimmunity), and those with intermediate affinity survive.

The thymus is composed of two identical lobes and is located anatomically in the anterior superior "Mediastinum"

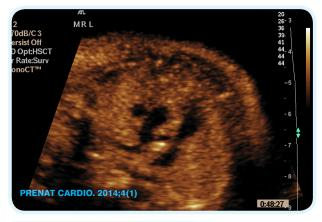

Photo 2. Right aortic arch and normal thymus

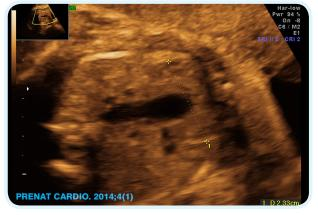

Photo 3. Abnormal mediastinum due to congenital heart defect and thymus measurement

in front of the heart and behind the "Sternum".

Histologically, each lobe of the thymus can be divided into a central and peripheral cortex which is surrounded by an outer capsule. The cortex and medulla play different roles in the development of T-cells. Cells in the thymus can be divided into thymic stromal cells and cells of hematopoietic origin (derived from bone marrow resident). Developing T-cells are referred to as thymocytes and are of hematopoietic origin. Stromal cells include thymic cortical epithelial cells, thymic medullary epithelial cells, and dendritic cells.

The thymus provides an inductive environment for the development of T-lymphocytes from hematopoietic progenitor cells. In addition, thymic stromal cells allow for the selection of a functional and self-tolerant T-cell repertoire. Therefore, one of the most important roles of the thymus is the induction of central tolerance.

The thymus is largest and most active during the neonatal and pre-adolescent periods. By the early teens, the thymus begins to atrophy and thymic stroma is mostly replaced by adipose (fat) tissue. Nevertheless, residual T lymphopoiesis continues throughout adult life.

WHY IT IS IMPORTANT TO EVALUATE THE FETAL THYMUS

One of the first publications on the identification of the thymus in newborns with heart defects was released in 1995 by Yeager & Sanders ¹.

Visualization of the fetal thymus by ultrasound was reported for the first time about 25 years ago ², but significant interest in the fetal thymus increased after the year 2000 with the advent of high-resolution ultrasound, which enabled more precise demarcation of the shape and border of the thymus ^{3, 4, 5, 6.}

The thymus is an essential part of the adaptive immune system both prenatally and postnatally. It develops from the third pharyngeal pouch, which gives rise to endodermal-derived thymus cortical epithelium and the third pharyngeal cleft that is thought to give rise to

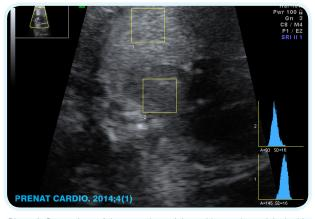

Photo 4. Comparison of thymus echogenicity and lung echogenicity by histogram

ectodermal-derived medullary thymus epithelium. The fetal thymus grows rapidly in utero reaching its greatest relative size at the time of birth.

During the past decade there has been a growing interest in assessing fetal thymic size using high-resolution ultrasound in examining fetuses with impaired thymic growth. A hypoplastic fetal thymus is typically found in association with 22q11 deletion (del.22q11), ^{4, 5, 6 7, 8,9} in fetuses with intrauterine growth restriction (IUGR), ^{10,11} or prematurity, as well as trisomies 21, 18 and 13 ^{12, 13}.

When fetal CHDs are present, especially conotruncal anomalies, assessment of fetal TV may be helpful. Fetal TV may become helpful in deciding when to test for the 22q11 microdeletion, in addition to a standard fetal karyotype ¹⁴.

Fetal thymus was evaluated both in singelton and in twin fetuses ¹⁵. Their ndings also suggest that the perimeter and transverse diameters of the fetal thymus in uncomplicated singleton and twin pregnancies are similar and are not affected by twin order or chorionicity.

The fetal thymus size does not affect the sex of the fetus $^{\rm 16}$

Decreased thymus size was noticed in full-term newborn infants of smoking mothers $^{\rm 17}$.

Recent research suggests that many adult chronic, degenerative diseases are at least in part the result of

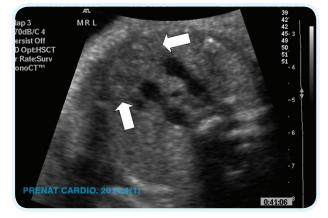

Photo 5. Right aortic arch and abnormal thymus

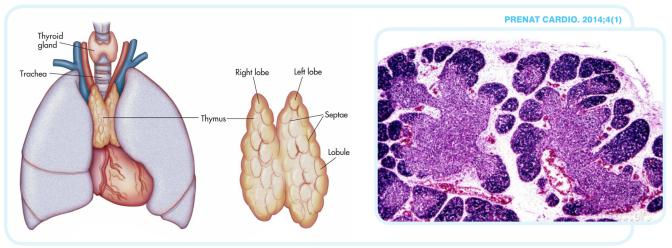

Figure 1. Thymus

fetal and early infant programming of cardiovascular and endocrine systems, and evidence is mounting for an association between low birthweight and adult hypertension, coronary heart disease and diabetes. However, the implications of early enviroments for the development and function of the immune system in adulthood are unknown.

It was found recently that prenatal undernutrition is associated with reduced antibody response to typhoid vaccination in adolescents from the Philippines, whereas postnatal diarrheal morbidity and rapid weight gain are positively associated with immunocompetence ¹⁸.

MEASUREMENTS OF THE THYMUS:

The thymus is identi ed in the three vessels and trachea view, between the great vessels posteriorly and the posterior chest wall anteriorly. The intrathoracic mediastinal diameter is measured, along a line traced between the anterior edge of the thoracic vertebral body posteriorly and the internal edge of the sternum anteriorly. Along this line the anteroposterior diameter of the thymus is measured, between the border of the transverse aortic arch posteriorly and the posterior chest wall anteriorly.

Several studies have reported the reference ranges of different parameters representing thymic size, such as the perimeter, transverse diameter, three-dimensional thymic volume and TT-ratio or volume contrast imaging

In normal fetuses, the TT-ratio did not vary with gestational age between 15 weeks and term, having a mean \pm SD value of 0.4417 \pm 0.043 (95% Cl, 0.357–0.526).

At 19 weeks of gestation, the average transverse diameter was 12 mm, at 33 weeks the diameter in mm was equal to the number of gestational weeks (i.e. 33 mm) and at term it was slightly greater than the number of gestational weeks. This growth pattern is similar to those of other fetal organs, such as liver, kidney, thyroid colon and rectum. The average transverse thymic diameter in mm was similar to the AC in cm, especially in the second trimester, which may be very useful information in day-today fetal sonography and echocardiography ¹⁹. Results from analysis of Gamez ¹⁵ suggest that fetal thymic measurements between 19 and 38 weeks' of gestation can be obtained in almost 96% of pregnancies. The failure rate to obtain thymic measurements was 12.5% in twins and 2.8% in singleton pregnancies, with failure more likely to occur towards the end of pregnancy.

According to Achiron the thymus could not be visualized in only a few cases, due to maternal obesity or fetal position, so an accurate sonographic evaluation was obtained in over 99% of cases, interobserver variability was 3.1% and reproducibility of 98%³.

There are also publications about new methods of thymus assessment: by MRI ²⁰ and using four-dimensional spatiotemporal image correlation volumes ²¹, or by 3 dimensional ultrasound ²². However simple methods from 2D are still used ^{23,24}.

It might be important to evaluate thymus both in singleton as well as in twin pregnancies. According to Copel ¹⁴ and Gomez¹⁵ transverse diameter of thymus was similar in normal singleton and twin fetuses throughout the pregnancy. Therefore, when assessing the size of the fetal thymus in twins, the normative data from normal singleton fetuses can be used reliably.

References:

^{1.} Yeager SB, Sanders SP. Echocardiographic identification of thymic tissue in neonates with congenital heart disease. Am Heart J 1995; 129: 837–9.

^{2.} Felker RE, Cartier MS, Emerson DS, Brown DL. Ultrasound of the fetal thymus. J Ultrasound Med 1989; 8: 669–673.

^{3.} Zalel Y, Gamzu R, Mashiach S, Achiron R. The development of the fetal thymus: an in utero sonographic evaluation. Prenat Diagn. 2002 Feb;22(2):114-7.

4. Machlitt A, Tennstedt C, Körner H, Bommer C, Chaoui R. Prenatal diagnosis of 22q11 microdeletion in an early second-trimester fetus with conotruncal anomaly presenting with increased nuchal translucency and bilateral intracardiac echogenic foci. Ultrasound Obstet Gynecol. 2002 May;19(5):510-3.

5. Chaoui R, Körner H, Bommer C, Kalache KD. Fetal thymus and the 22q11.2 deletion. Prenat Diagn. 2002 Sep;22(9):839-40.

6. Bartel H. Embriologia PZWL 2004.

7. Cho JY, Min JY, Lee YH, McCrindle B, Hornberger LK, Yoo SJ. Diameter of the normal fetal thymus on ultrasound. Ultrasound Obstet Gynecol. 2007 Jun;29(6):634-8.

8. Chaoui R, Kalache KD, Heling KS, Tennstedt C, Bommer C, Körner H. Absent or hypoplastic thymus on ultrasound: a marker for deletion 22q11.2 in fetal cardiac defects. Ultrasound Obstet Gynecol. 2002 Dec;20(6):546-52.

9. Barrea C, Yoo SJ, Chitayat D, Valsangiacomo E, Winsor E, Smallhorn JF, Hornberger LK. Assessment of the thymus at echocardiography in fetuses at risk for 22q11.2 deletion. Prenat Diagn. 2003 Jan;23(1):9-15.

10. Volpe P, Marasini M, Caruso G, Marzullo A, Buonadonna AL, Arciprete P, Di Paolo S, Volpe G, Gentile M. 22q11 deletions in fetuses with malformations of the outflow tracts or interruption of the aortic arch: impact of additional ultrasound signs. Prenat Diagn. 2003 Sep;23(9):752-7.

11. Chaoui R, Heling KS, Lopez AS, Thiel G, Karl K. The thymicthoracic ratio in fetal heart defects: a simple way to identify fetuses at high risk for microdeletion 22q11. Ultrasound Obstet Gynecol. 2011 Apr;37(4):397-403. doi: 10.1002/uog.8952. Epub 2011 Mar 4.

12. Bataeva R, Bellsham-Revell H, Zidere V, Allan LD. Reliability of fetal thymus measurement in prediction of 22q11.2 deletion: a retrospective study using four-dimensional spatiotemporal image correlation volumes. Ultrasound Obstet Gynecol. 2013 Feb;41(2):172-6. doi: 10.1002/uog.11194.

13. learo E, Oberto M, Oggè G, Botta G, Pace C, Gaglioti P, Todros T. Thymic volume in healthy, small for gestational age and growth restricted fetuses. Prenat Diagn. 2012 Jul;32(7):662-7. doi: 10.1002/pd.3883. Epub 2012 Apr 30.

14. Cromi A, Ghezzi F, Raffaelli R, Bergamini V, Siesto G, Bolis P. Ultrasonographic measurement of thymus size in IUGR fetuses: a marker of the fetal immunoendocrine response to malnutrition. Ultrasound Obstet Gynecol 2009; 33: 421–426.

15. De Leon-Luis J, Santolaya J, Gamez F, Pintado P, Perez R, Ortiz-Quintana L. Sonographic thymic measurements in Down syndrome fetuses. Prenat Diagn. 2011 Sep;31(9):841-5. doi: 10.1002/pd.2783. Epub 2011 Jul 24.

16. Karl K, Heling KS, Sarut Lopez A, Thiel G, Chaoui R.Thymic-thoracic ratio in fetuses with trisomy 21, 18 or 13. Ultrasound Obstet Gynecol. 2012 Oct;40(4):412-7. doi: 10.1002/uog.11068.

17. Mohamed N1, Eviston DP, Quinton AE, Benzie RJ, Kirby AC, Peek MJ, Nanan RK Smaller fetal thymuses in pre-eclampsia: a prospective cross-sectional study. Ultrasound Obstet Gynecol. 2011 Apr;37(4):410-5. doi: 10.1002/uog.8953. Epub 2011 Mar 7.

18. Gamez F, De Leon-Luis J, Pintado P, Perez R, Robinson JN, Antolin E, Ortiz-Quintana L, Santolaya-Forgas J. Fetal thymus size in uncomplicated twin and singleton pregnancies. Ultrasound Obstet Gynecol. 2010 Sep;36(3):302-7. doi: 10.1002/uog.7578. (PDF freee)

19. De Leon-Luis J, Ruiz Y, Gamez F, Pintado P, Oyelese Y, Pereda A, Ortiz-Quintana L, Santolaya-Forgas J Comparison of measurements of the transverse diameter and perimeter of the fetal thymus obtained by magnetic resonance and ultrasound imaging. J Magn Reson Imaging. 2011 May;33(5):1100-5. doi: 10.1002/jmri.22547. 20. Li L, Bahtiyar MO, Buhimschi CS, Zou L, Zhou QC, Copel JA Assessment of the fetal thymus by two- and three-dimensional ultrasound during normal human gestation and in fetuses with congenital heart defects. Ultrasound Obstet Gynecol. 2011 Apr;37(4):404-9. doi: 10.1002/uoq.8853. Epub 2011 Jan 28.

21. Ruano R, Benachi A, Aubry MC, Dumez Y, Dommergues M. Volume contrast imaging: A new approach to identify fetal thoracic structures. J Ultrasound Med. 2004 Mar;23(3):403-8.

22. Musilova I, Kacerovsky M, Reslova T, Tosner J. Ultrasound measurements of the transverse diameter of the fetal thymus in uncomplicated singleton pregnancies. Neuro Endocrinol Lett. 2010;31(6):766-70.

23. Paladini D. How to identify the thymus in the fetus: the thy-box. Ultrasound Obstet Gynecol. 2011 Apr;37(4):488-92. doi: 10.1002/ uog.8854. Epub 2011 Jan 25.

Conflict of interest: The authors declare no conflict of interest Author does not report any financial or personal links with other persons or organizations, which might affect negatively the content

of this publication and/or claim authorship rights to this publication